

medicina intensiva

medicina intensiva

In

http://www.medintensiva.org/

IMAGES IN INTENSIVE MEDICINE

Harlequin syndrome: a picture speaks a thousand words



Síndrome de arlequín: una imagen vale más que mil palabras

Jorge Martínez-Solano^{a,*}, Nerea Alava-Echevarría^b, Iago Sousa-Casasnovas^a

A 56-year-old man presented with profound shock and unresponsive hypoxemia. Pulmonary embolism was suspected given the extremely dilated right ventricle with septal flattening. It was decided then to start peripheral veno-arterial

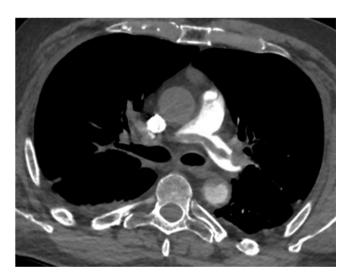

Figure 1

DOI of original article: https://doi.org/10.1016/j.medin.2024.

E-mail address: jorge92ms@gmail.com (J. Martínez-Solano).

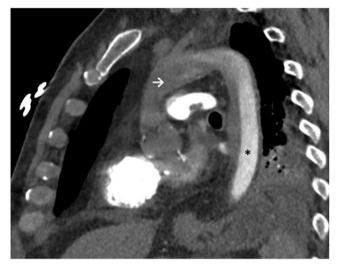

Figure 2

extracorporeal membrane oxygenation (VA-ECMO) through bedside cannulation. 72 h later, the patient was on unfractionated heparin, had recovered from multiorgan failure without neurological impairment and vasopressors had been withdrawn. However, persistent hypoxemia and right ventricle dysfunction challenged ECMO weaning. A computed tomography confirmed the diagnosis (Fig. 1) and provided evidence of the harlequin syndrome (Fig. 2) as the two bloodstreams, the native cardiac output and oxygenated

^a Cardiology Department, Hospital General Universitario Gregorio Marañón, Instituto de Investigación Sanitaria (IiSGM), Facultad de Medicina, Universidad Complutense y CIBERCV, Madrid, Spain

^b Radiology Department, Hospital General Universitario Gregorio Marañón, Madrid, Spain

^{*} Corresponding author.



Figure 3

ECMO return, meet in the watershed area. Subsequently, the patient underwent a successful transcatheter pulmonary thromboaspiration (Fig. 3) and could be weaned from mechanical ventilation and ECMO the following days. He was discharged two weeks later without further complications.

Authors' contribution

Conception, design and writing the article JMS and ISC. Analysis and image collection NAE.

Conflict of interest

None.

Funding source

None.