

medicina intensiva





IMAGES IN INTENSIVE MEDICINE

Nutrithorax: an uncommon differential diagnosis of the plankton sign



Nutritórax: un diagnóstico diferencial poco común del signo del plancton

Isabel Canas-Pérez*, David Pérez-Torres, Cristina Cuenca-Rubio

Servicio de Medicina Intensiva, Hospital Universitario Río Hortega, Gerencia Regional de Salud de Castilla y León (SACYL), 47012, Valladolid, Spain

Available online 22 May 2024

A 77-year-old woman was admitted to the hospital for bowel obstruction. A central line was placed in the right subclavian vein to initiate parenteral nutrition in the setting of a non-operative management strategy. On admission day 4, the patient developed acute respiratory failure, requiring ICU admission. Point-of-care pleural ultrasound revealed a complex, non-septated massive right pleural effusion with swirling, punctiform internal echoes (plankton sign) (Fig. 1, Video 1). A chest X-ray prior to drainage insertion confirmed the massive effusion (Fig. 2) and revealed displacement of the tip of the central line, compared to the immediate control after its insertion. A thoracostomy catheter was placed, demonstrating a milky-white output from the pleural space (Fig. 3), with high triglyceride (2503 mg/dL), low cholesterol (<20 mg/dL), and high glucose (682 mg/dL) levels, consistent with nutrithorax. Although uncommon, vascular trauma or

DOI of original article: https://doi.org/10.1016/j.medin.2024. 04.009

Corresponding author.

E-mail addresses: icanasp@saludcastillayleon.es

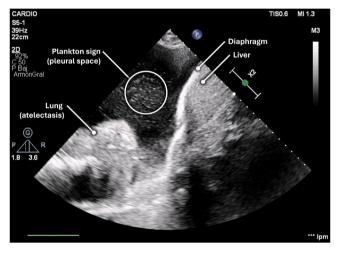

Figure 1

direct leakage may cause nutrithorax that may be identified with ultrasound.

https://doi.org/10.1016/j.medine.2024.05.004

2173-5727/© 2024 Elsevier España, S.L.U. and SEMICYUC. All rights are reserved, including those for text and data mining, AI training, and similar technologies.

⁽I. Canas-Pérez), dperezt@saludcastillayleon.es (D. Pérez-Torres), ccuencaru@saludcastillayleon.es (C. Cuenca-Rubio).

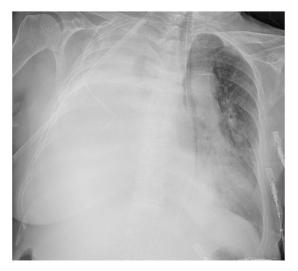

Figure 2

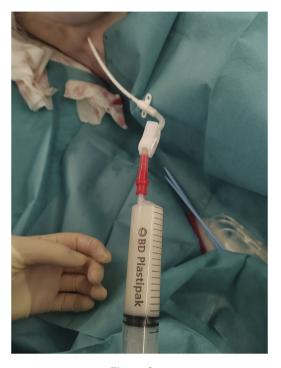

Figure 3

Statements and declarations

These images have not been previously published.

Conflict of interest

On behalf of all authors, the corresponding author states that there is no conflict of interest.

Ethics approval

Informed consent was waived according to local regulations.

Financial support

None.

Appendix A. Supplementary data

Supplementary material related to this article can be found, in the online version, at doi:https://doi.org/10.1016/j.medin.2024.04.009.