

## medicina intensiva



http://www.medintensiva.org/

## IMAGES IN INTENSIVE MEDICINE

## Hydropneumothorax diagnosed by lung ultrasound in a COVID-19 patient



Diagnóstico de hidroneumotórax por ecografía pulmonar en un paciente con la COVID-19

P. Blanco<sup>a,b,\*</sup>, L. Figueroa<sup>a,b</sup>, M.F. Menéndez<sup>a</sup>

Available online 17 September 2021

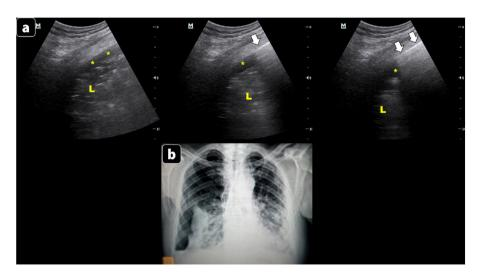

Figure 1

E-mail address: ohtusabes@gmail.com (P. Blanco).

<sup>&</sup>lt;sup>a</sup> High-dependency Unit/Critical Care COVID-19 Unit (UCIM), Hospital ''Dr. Emilio Ferreyra'', Necochea, Argentina

<sup>&</sup>lt;sup>b</sup> Department of Teaching and Research, Hospital ''Dr. Emilio Ferreyra'', Necochea, Argentina

<sup>\*</sup> Corresponding author.

Among the several signs of pneumothorax on lung ultrasound (LUS), a definite one is the presence of the lung point, which is observed as the contact between the sliding and non-sliding lung (Video 1). There is also an unusual sign of pneumothorax, which is called the ''hydro-point'', as depicted in a 70-year-old male patient with COVID-19 pneumonia. Here, the air in the pleura (pneumothorax, arrows) contacts intermittently with the pleural fluid (pleural effusion, asterisks) within the respiratory cycles (Fig. 1a; L: lung consolidation and Video 2). Chest X-ray showed a similar picture (Fig. 1b). The hydro-point defines the presence of hydropneumothorax and is best assessed with a convex or phased-array probe in basal lateral or posterolateral views of the thorax. Intensivists should be aware of this sign to aid in diagnosis of pneumothorax in the presence of pleural effusion.

## Appendix A. Supplementary data

Supplementary data associated with this article can be found, in the online version, at doi:10.1016/j.medin.2021.08.009