thank those who collaborated in the spreading and design of this survey. Also, thanks to all those who participated in the survey. This study falls within the framework of a doctoral thesis conducted at Universidad Autónoma de Barcelona Medical School, Barcelona, Catalonia, Spain.

Appendix A. Supplementary data

Supplementary material related to this article can be found, in the online version, at doi:https://doi.org/10.1016/ j.medin.2021.08.010.

References

- 1. Herrero Meseguer JI, Lopez-Delgado JC, Martínez García MP. Recommendations for specialized nutritional-metabolic management of the critical patient: Indications, timing and access routes. Metabolism and Nutrition Working Group of the Spanish Society of Intensive and Critical Care Medicine and Coronary Units (SEMICYUC). Med Intensiva. 2020;44 Suppl 1:33-8, http://dx.doi.org/10.1016/j.medin.2019.12.017.
- 2. Singer P, Blaser AR, Berger MM, Alhazzani W, Calder PC, Casaer MP, et al. ESPEN guideline on clinical nutrition in the intensive care unit. Clin Nutr. 2019;38:48-79, http://dx.doi.org/10.1016/j.clnu.2018.08.037.
- 3. Schörghuber M, Fruhwald S. Effects of enteral nutrition on gastrointestinal function in patients who are critically ill. Lancet Gastroenterol Hepatol. 2018;3:281-7, http://dx.doi.org/10.1016/S2468-1253(18)30036-0.
- 4. Buchman AL, Moukarzel AA, Bhuta S, Belle M, Ament ME, Eckhert CD, et al. Parenteral nutrition is associated with intestinal morphologic and functional changes

- in humans. J Parenter Enter Nutr. 1995;19:453-60, http://dx.doi.org/10.1177/0148607195019006453.
- 5. Sun X, Spencer AU, Yang H, Haxhija EQ, baum DH. Impact of caloric intake on parenteral nutrition-associated intestinal morphology and mucosal barrier function. J Parenter Enter Nutr. 2006;30:474-9, http://dx.doi.org/10.1177/0148607106030006474.
- 6. Montejo JC, Jiménez J, Ordóñez J, Caparrós T, García A, Ortiz C, et al. Complicaciones gastrointestinales de la nutrición enteral en el paciente crítico. Med Intensiva. 2001;25:152-60.
- 7. Yébenes JC, Campins L, Martínez de Lagran I, Bordeje L, Lorencio C, Grau T, et al. Nutritrauma: A key concept for minimising the harmful effects of the administration of medical nutrition therapy. Nutrients. 2019;11:1775, http://dx.doi.org/10.3390/nu11081775.
- 8. Jarden RJ, Sutton LJ. A practice change initiative to improve the provision of enteral nutrition to intensive care patients. Nurs Crit Care. 2015;20:242-55, http://dx.doi.org/10.1111/nicc.12107.
- L. Pérez-Cordón a,*, J.C. Yébenes b, I. Martínez de Lagrán b, L. Campins^a
- ^a Servicio de Farmacia, Hospital de Mataró, Mataró, Barcelona, Spain
- ^b Servicio de Medicina Intensiva, Hospital de Mataró, Mataró, Barcelona, Spain

Corresponding author.

rights reserved.

E-mail address: lperez@csdm.cat (L. Pérez-Cordón). 15 July 2021 29 August 2021

https://doi.org/10.1016/j.medine.2022.06.003 2173-5727/ © 2021 Elsevier España, S.L.U. and SEMICYUC. All

Use of thoracic ultrasound in the assessment and follow-up of seriously ill children due to pediatric inflammatory multisystemic syndrome: Observational prospective study*



Utilidad de la ecografía torácica en la valoración y seguimiento del niño grave por síndrome inflamatorio multisistémico pediátrico: estudio prospectivo observacional

To the Editor,

In adults, the infection due to the new variant of SARS-CoV-2 coronavirus manifests as severe pneumonia and/or acute respiratory distress syndrome. In this group, thoracic ultra-

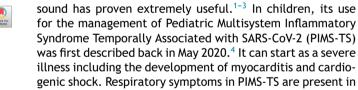

30%-60% of the cases⁴ and the use of imaging modalities like x-rays or ultrasounds is a common thing.

The objective of this study is to describe the observations made through thoracic ultrasound of a cohort of patients diagnosed with PIMS-TS. The possible clinical, therapeutic, and analytic correlate adds to this description with an intention to assess its possible utility. This was an observational, prospective, and descriptive study conducted from August 2020 through March 2021 in a tertiary hospital pediatric intensive care unit (PICU). All patients under 18 years with a diagnosis of PIMS-TS admitted during this period were included. The study has been approved by the center research ethics committee. No funding whatsoever was received to conduct the study.

After including the patient, before signing the informed consent, a thoracic ultrasound was performed within the first 24h after admission, 48h later, and before hospital discharge. In those patients who needed some kind of respiratory support, the ultrasound was performed after starting this support. Ultrasounds were performed by the lead investigator. The Sonosite M-Turbo® ultrasound sys-

^{*} Please cite this article as: González-Brabin A, Cabrero-Hernández M, A. García-Salido A, Leoz-Gordillo I, Iglesias-Bouzas MI, Nieto-Moro M, Utilidad de la ecografía torácica en la valoración y seguimiento del niño grave por síndrome inflamatorio multisistémico pediátrico: estudio prospectivo observacional, Medicina Intensiva. 2022;46:477-480.

tem with high-frequency linear probe was used (6–13 MHz). A total of 12 areas were assessed (6 due to hemithorax) were assessed: 8 anterolateral, and 4 posterior (Appendix B; figure 1 of the electronic supplementary data). The scoring scale used was based on the study conducted by Smith et al.⁵ Each area assessed received a maximum of 3 points, and the sum of each one of them defined the final score (Appendix B; figure 2 of the electronic supplementary data).

Data on demographics and therapeutics, care-related interventions, additional tests, and quantitative (score) and qualitative results (presence or absence of damage to anterior fields, pleural effusion, subpleural consolidations, interstitial pattern, white lung, pleural disorders) of the ultrasound were collected.

Categorical variables were described as absolute frequencies. Quantitative variables did not follow a normal distribution, and the median was used as a centrality measure, and the range as a dispersion measure. Data analysis was performed using non-parametric tests (Spearman correlation coefficient and Mann-Whitney U test). P values < .05 were considered statistically significant.

A total of 15 patients—10 males—without a significant past medical history were included. The RT-PCR tested positive for SARS-CoV-2 in 2/15 patients (both IgG-positive),

Table 1 Overall characteristics and data associated with admission.

	Median	Range
Age (years)	11	3.7-15.5
Days of evolution prior to admission	5	2-7
Length of stay [ICU (days])	4	2-8
Length of stay [Hospital (days])	9	6-20
PRIMS score (within first 24h)	4	0-11
O ₂ saturation at admission (%)	98	97-100
Heart rate at admission (bpm)	118	97-159
Mean arterial pressure (percentile)	P5-50	P5-50
Respiratory rate at admission (bpm)	28	18-41
SatO ₂ /FiO ₂ at admission	350	260-460

PRIMS, Pediatric Risk Mortality Score⁸; SatO₂/FiO₂, oxygen saturation as measured by pulse oximetry (Spo2)/fraction of inspired oxygen (Fio2) (SF) ratio.

and IgG-SARS-CoV-2 was found in 14/15 patients. Clinical-demographic characteristics are shown on Table 1. No patient died.

The median score in the ultrasound within the first 24h was 14 points (3-27), and it was positively associated with the length of stay at the PICU setting (P = .038,

Table 2 Findings made on the thoracic x-ray, thoracic ultrasound score within the first 24 h, and maximum respiratory support needed by the patient.

No. of patient	Thoracic Rx at admission	Thoracic ultrasound score (<24 h)	Maximum respiratory support
1	Normal	6.00	Nasal cannula
2	Bilateral perihilar infiltrates, left consolidation in the	18.00	HFO
	retrocardiac region. Minimum bilateral pleural effusion		
3	Normal	12.00	No support
4	Normal	7.00	No support
5	Normal	3.00	Nasal cannula
6	Bibasilar infiltrates with retrocardiac consolidation	18.00	Nasal cannula
7	Normal	14.00	Nasal cannula
8	No x-ray performed	7.00	Nasal cannula
9	Normal	12.00	HFOT
10	Retrocardiac opacity compatible with lower left lobe consolidation	26.00	HFOT
11	Bilateral perihilar peribronchial infiltrates	29.00	HFOT
12	Normal	20.00	Nasal cannula
13	Normal	11.00	No support
14	Consolidation in left lower lobe. Minimum bilateral pleural effusion.	27.00	HFOT
15	Normal	14.00	No support

The maximum respiratory support matches the respiratory support administered at admission. HFOT, high-flow oxygen therapy; Rx, x-ray.

r=0.5574). No association was found with the length of stay at the hospital (P=.893) (Appendix B; Table 1 of the electronic supplementary data). Damage was bilateral in all the cases, while the presence of «pleural disorders» was the most common finding (14/15) followed by the presence of «B lines» (13/15), «white lung» (12/15), and «subpleural consolidation» patterns (11/15).

Such findings persist on the ultrasound at discharge although in fewer areas, thus reducing the score obtained.

The number of areas with scores ≥ 2 per ultrasound performed revealed a median of 5 areas (0–11). More areas with scores ≥ 2 were associated with longer PICU stays (P=.008, r=0.671) being non-significant compared to the length of stay at the hospital (P=.879). Damage to the anterior fields of both hemithoraxes and pleural effusion was reported in 10/15 patients, but this was totally unrelated to the length of stay (hospital/PICU).

Thoracic x-rays were performed in 14/15 patients, and disorders were found in 5 of these (Table 2). Regarding the remaining additional tests performed, no association was found between results and the score obtained within the first 24h or the number of areas with scores ≥ 2 (Appendix B; Table 2 of the electronic supplementary data).

Upon arrival, 11 patients required some type of ventilation and the need for high-flow oxygen therapy (HFOT) was found in 5 patients (Table 2). No invasive/non-invasive mechanical ventilation was required whatsoever.

HFOT was kept for 5 days (3–8) in those patients who needed it, and overall, some type of ventilation (nasal cannula/ HFOT) was kept for 4 days (1–10). The need for HFOT was associated with higher scores in the ultrasound within the first 24h, as well as with more areas with scores ≥ 2 (P=.018, and P=.023, respectively). However, it was totally unrelated to damage to the anterior fields or to the presence of pleural effusion (P=.439 and P=.464, respectively)

Regarding inotropic support, catecholamines were stared at admission in 7/15 patients. Noradrenaline was used in all the cases and changed for milrinone in 2 patients after confirmation of myocardial dysfunction (Appendix B; table 3 of the electronic supplementary data). A correlation was reported between the score obtained within the first 24h, and the need for catecholamines (P = .005).

In the series described, the thoracic ultrasound allowed us to assess the pulmonary parenchyma at bedside in patients with PIMS-TS. In the sample studied ultrasound abnormalities were seen in all the patients even in those without radiographic damage showing greater sensitivity, which may have been interesting in the presence of clinical implications. Five patients showed radiographic damage, a similar finding to that made in in other studies.^{6,7} Also, these patients had higher ultrasound scores.

Therefore, in our series, the ultrasound score within the first 24h was associated with the use of HFOT, the need for

inotropic drugs, and the length of stay at the PICU setting. Also, the number of areas with scores ≥ 2 was also useful and anticipated more days at the PICU, and the need for HFOT.

In conclusion, in the series study, performing a pulmonary ultrasound for the management of PIMS-TS seems to provide information of interest. The low number of cases included limits its external validity, which is a logical reason to keep investigating and developing multicenter trials to confirm our findings.

Appendix A. Supplementary data

Supplementary material related to this article can be found, in the online version, at doi:https://doi.org/10.1016/j.medin.2021.08.008.

References

- Peng QY, Wang XT, Zhang LN, Chinese Critical Care Ultrasound Study Group (CCUSG). Findings of lung ultrasonography of novel corona virus pneumonia during the 2019–2020 epidemic. Intensive Care Med. 2020;46:849–50, http://dx.doi.org/10.1007/s00134-020-05996-6.
- 2. Allinovi M, Parise A, Giacalone M, Amerio A, sante M, Odone Α, et al. Lung ultrasound support diagnosis and monitoring of COVID-19 pneu-Ultrasound Med Biol. 2020;46(11):2908-17, monia. http://dx.doi.org/10.1016/j.ultrasmedbio.2020.07.018.
- Fraile Gutiérrez V, Ayuela Azcárate JM, Pérez Torres D, Zapata L, Rodríguez Yakushev AL, Ochagavía Calvo A. Ecografía en el manejo del paciente crítico con infección por SARS-CoV-2 (COVID-19): una revisión narrativa. Med Intensiva. 2020;44:551-65, http://dx.doi.org/10.1016/j.medin.2020.04.016.
- García-Salido A, Antón J, Martínez-Pajares JD, Giralt Garcia G, Gómez Cortés B, Tagarro A, et al. Spanish consensus document on diagnosis, stabilisation and treatment of pediatric multisystem inflammatory syndrome related to SARS-CoV-2 (SIM-PedS). An Pediatr (Barc). 2021;94(2):116.e1-11 https://doi.org/10.1016/j.anpedi.2020.09.005
- Smith MJ, Hayward SA, Innes SM, Miller A. Point-ofcare lung ultrasound in patients with COVID-19 - a narrative review. Anaesthesia. 2020;75(8):1096-104, http://dx.doi.org/10.1111/anae.15082.
- Pouletty M, Borocco C, Ouldali N, Caseris M, Basmaci R, Lachaume N, et al. Paediatric multisystem inflammatory syndrome temporally associated with SARS-CoV-2 mimicking Kawasaki disease (Kawa-COVID-19): a multicentre cohort. Ann Rheum Dis. 2020;79(8):999-1006, http://dx.doi.org/10.1136/annrheumdis-2020-217960.
- Felsenstein S, Willis E, Lythgoe H, McCann L, Cleary A, Mahmood K, et al. Presentation, treatment response and short-term outcomes in paediatric multisystem inflammatory syndrome temporally associated with SARS-CoV-2 (PIMS-TS). J Clin Med. 2020;9(10):3293, http://dx.doi.org/10.3390/jcm9103293.
- Pollack MM, Holubkov R, Funai T, Dean JM, Berger JT, Wessel DL, et al. The pediatric risk of mortality score: update 2015. Pediatr Crit Care Med. 2016;17(1):2-9, http://dx.doi.org/10.1097/PCC.0000000000000558.

SCIENTIFIC LETTER

A. González-Brabin*, M. Cabrero-Hernández, A. García-Salido, I. Leoz-Gordillo, M.I. Iglesias-Bouzas, M. Nieto-Moro

Unidad de Cuidados Intensivos pediátricos, Hospital Infantil Universitario Niño Jesús, Madrid, Spain Corresponding author.

E-mail address: anthobrabin@gmail.com (A. González-Brabin).

https://doi.org/10.1016/j.medine.2022.06.002 2173-5727/ © 2021 Elsevier España, S.L.U. and SEMICYUC. All rights reserved.