

medicina intensiva

IMAGES IN INTENSIVE MEDICINE

Wellens Syndrome: Be aware of T wave inversion Síndrome de Wellens: tenga en cuenta la inversión de onda T

M.C. Martínez-Ávila^{a,*}, C.I. Herrera-Arrieta^b, Z.M. Mondol-Almeida^c

^a Intensive Care Unit, Nuevo Hospital Bocagrande, Cartagena, Colombia

^b Emergency Assessment Unit, Nuevo Hospital Bocagrande, Cartagena, Colombia

^c Internal Medicine Department, Nuevo Hospital Bocagrande, Cartagena, Colombia

Available online 29 October 2022

A 48-year-old female presented to emergency room complaining episode of 4-days of retrosternal chest pain at rest, radiated to her back, jaw and left arm, associated with dyspnea. She was hemodynamically stable. Physical examination, routine laboratory test, biomarkers of cardiac injury and X-ray were unremarkable. Electrocardiogram (ECG) showed t-wave inversion in leads v1-v6 with no st deviation, normal R wave progression and no pathological q waves (Fig. 1A), another ECG was taken while asymptomatic (Fig. 1B).

Cineangiocardiography showed Wellens Syndrome with a severe 95% stenosis in proximal anterior descending artery (Fig. 2), echocardiogram with preserved myocadiac function. Coronary artery bypass graft surgery was performed without complications. Patient was discharged fully asymptomatic with standard medical therapy and concerning lifestyle changes.

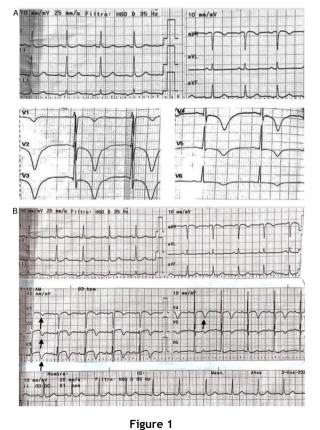

Corresponding author.

E-mail address: cristina.martinezavila@gmail.com (M.C. Martínez-Ávila).

i igi

https://doi.org/10.1016/j.medine.2021.03.006

2173-5727/© 2021 Elsevier España, S.L.U. and SEMICYUC. All rights reserved.





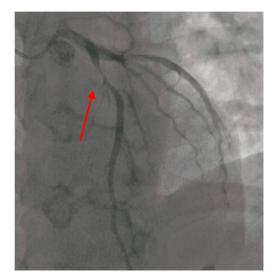

Figure 2