

IMAGES IN INTENSIVE MEDICINE

Esophagogastric and portal pneumatosis secondary to severe chest trauma Neumatosis esofagogástrica y portal secundaria a traumatismo torácico grave

Manuel Fernández Caro*, Maria Luisa Gascón Castillo

Unidad de Medicina Intensiva, Hospital Universitario Virgen del Rocío, Sevilla, Spain Received 28 March 2023; accepted 15 April 2023 Available online 31 May 2023

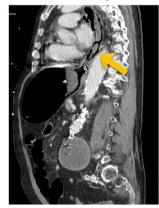

Figure 1XXX.

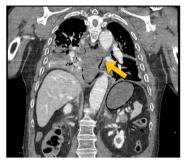

Figure 2XXX.

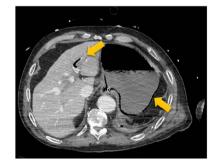

Figure 3XXX.

This is the case of an 80-year-old man with no relevant past medical history regarding the case he is a admitted for to the ICU after being run over by a vehicle. The patient had a Glasgow Coma Score (GCS) of 7 points, respiratory failure with flail chest, and showed hemodynamic instability. Upon arrival at the emergency department, the whole-body CT scan performed revealed multiple fractures of bilateral rib arcs, but no images consistent with esophagogastric pneumatosis.

The patient was admitted to the ICU for continued care but had progressive worsening with refractory hypoxemia. A new imaging modality was performed 24h later that showed significant gastric chamber distention with pneumatosis in its wall and in the esophageal wall (Figs. 1 and 2).associated with portal pneumatosis in the main and left branches (Fig. 3). Given the patient's clinical context, the findings, although nonspecific, were indicative of the presence of gastric emphysema.

Conflict of interest

None whatsoever.

Funding

None reported.

DOI of original article: https://doi.org/10.1016/j.medin.2023.04.004

* Corresponding author. E-mail address: mfercar@outlook.es (M. Fernández Caro).

https://doi.org/10.1016/j.medine.2023.05.002

2173-5727/© 2023 Elsevier España, S.L.U. and SEMICYUC. All rights reserved.

